

## Wrist X-ray Guideline

**Routine:** 3 views

- PA
- PA OBLIQUE
- LATERAL
- CR centered to carpal bones with tight collimation



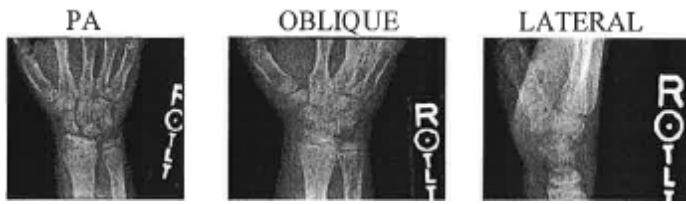

**Navicular/Scaphoid:** 4 views

- Routine 3 views as above.
- NAVICULAR/SCAPHOID view - Ulnar deviation with central ray (CR) angled 15-20 degrees proximally toward the elbow to direct the CR perpendicular to the scaphoid. Cone film to scaphoid.

